

Case Report

Cytomegalovirus-Induced Gastrointestinal Bleeding and Pancreatitis Complicating Severe Covid-19 Pneumonia: A Paradigmatic Case

Giacomo Marchi¹, Alice Vianello¹, Ernesto Crisafulli¹, Alessio Maroccia¹, Stefano Francesco Crinò², Sara Pecori³, Giulia A Zamboni⁴, Fulvia Mazzaferri⁵, Evelina Tacconelli⁵, and Domenico Girelli¹.

¹ Department of Medicine, Internal Medicine Unit, University Hospital of Verona, Verona, Italy.

² Department of Medicine, Gastroenterology and Digestive Endoscopy Unit, University Hospital of Verona, Verona, Italy.

³ Department of Diagnostics and Public Health, Section of Pathology, University Hospital of Verona, Verona, Italy.

⁴ Department of Diagnostics and Public Health, Section of Radiology, University Hospital of Verona, Verona, Italy. ⁵ Department of Diagnostics and Public Health, Section of Infectious Disease, University Hospital of Verona, Verona, Italy.

Competing interests: The authors declare no conflict of Interest.

Abstract. COVID-19 is a new pandemic disease whose pathophysiology and clinical description are still not completely defined.

Besides respiratory symptoms and fever, gastrointestinal (GI) symptoms (including especially anorexia, diarrhea, and abdominal pain) represent the most frequent clinical manifestations.

Emerging data point out that severe SARS-CoV-2 infection causes an immune dysregulation, which in turn may favor other infections.

Here we describe a patient with severe COVID-19 pneumonia who developed in the resolving phase abdominal pain associated with cytomegalovirus (CMV)-induced duodenitis with bleeding and pancreatitis.

A high level of suspicion toward multiple infections, including CMV, should be maintained in COVID-19 patients with heterogeneous clinical manifestations.

Keywords: Cytomegalovirus, SARS-CaV-2.

Citation: Marchi G., Vianello A., Crisafulli E., Maroccia A., Crinò S.F., Pecori S., Zamboni G.A., Mazzaferri F., Tacconelli E., Girelli D. Cytomegalovirus-induced gastrointestinal bleeding and pancreatitis complicating severe COVID-19 pneumonia: a paradigmatic case. Mediterr J Hematol Infect Dis 2020, 12(1): e2020060, DOI: <u>http://dx.doi.org/10.4084/MJHID.2020.060</u>

Published: September 1, 2020

Received: May 26, 2020

Accepted: August 7, 2020

This is an Open Access article distributed under the terms of the Creative Commons Attribution License (<u>https://creativecommons.org/licenses/by-nc/4.0</u>), which permits unrestricted use, distribution, and reproduction in any medium, provided the original work is properly cited.

Correspondence to: Giacomo Marchi. Piazzale L.A. Scuro 10, 37134, Verona, Italy. E-mail: giacomo.marchi@aovr.veneto.it.

Case Report.

A 73-year-old man was referred to the Emergency Department of our University Hospital because of fever, dry cough, and worsening dyspnea after contacts with two sons recently diagnosed with COVID-19. No gastrointestinal (GI) symptoms were present. History revealed multimorbidity characterized by type 2 diabetes mellitus, hypertension, atrial fibrillation, multivessel coronary artery disease (requiring repeated percutaneous angioplasty with stenting two years before), and a recent diagnosis of primary cutaneous large B-cell lymphoma (PCLBCL) leg type, localized at the right leg without extra-nodal involvement, which was treated with local radiotherapy two months before.

The presenting clinical and imaging picture suggested a severe acute respiratory syndrome (SARS). The patient was severely hypoxemic (paO2/FiO2 less than 100), chest X-ray, and computerized tomography (CT) (**Figure 1a**) revealed bilateral interstitial pneumonia. SARS-CoV-2 infection was diagnosed through polymerase chain reaction on a nasopharyngeal swab, and the patient was admitted to a dedicated

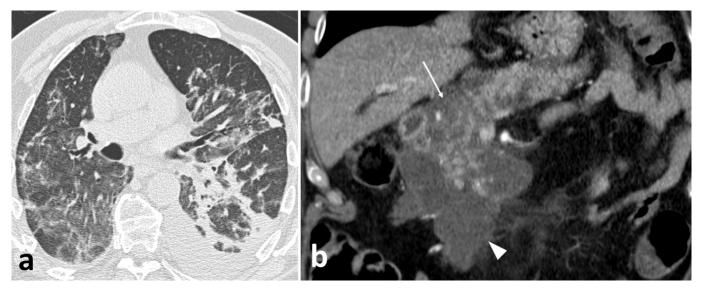

Figure 1. CT imaging. **a)** High resolution CT scan of the chest, showing extensive areas of ground-glass opacity, with strands of consolidation and left pleural effusion. **b)** Coronal arterial phase CT image shows areas of reduced parenchymal perfusion (arrow) and large peripancreatic collections (arrowhead).

COVID-19 area. High flows of oxygen and continuous positive airways pressure (CPAP) were started, and the patient was stimulated to pronation. Electrocardiogram confirmed atrial fibrillation with a normal OTc interval. Initial blood analysis showed C-reactive protein 263 mg/L, leukocytosis (16,610/mm³) with neutrophilia (15,940/mm³) and marked lymphocytopenia (260/mm³), ferritin 487 mcg/L, D-dimer 719 mcg/L, fibrinogen 8.91 g/L, LDH 287 U/L, lactate 2.9 mmol/L. Hemoglobin, platelets, creatinine, and liver enzymes were in the normal range. Lymphocyte subpopulations analysis revealed a marked reduction of CD4+ T-cells (100/mm³). Revision of previous records excluded any prior immunodeficiency. Empirical treatment was started with hydroxychloroquine 200 mg BID (after a loading dose of 400 mg BID for the first 24 hours), lopinavir/ritonavir 100/25 mg BID, methylprednisolone 80 mg OD (1 mg/kg) with subsequent tapering, and enoxaparin at therapeutic doses. Overall, the duration of the antiviral and methyl-prednisolone treatments was ten days. After an initial critical phase, the respiratory failure slowly improved so that the patient could be gradually weaned from CPAP from day 14 after admission.

However, on day 18, the patient developed epigastric pain, melena, hypotension, tachycardia, and a substantial drop of hemoglobin levels (from 14.5 to 10.6 After hemodynamic stabilization with g/dL). intravenous fluids and transfusion with two units of red blood cells, an upper endoscopy was performed, which showed multiple large and confluent ulcers in the first and second portions of the duodenum (Figure 2a), suggesting a Cytomegalovirus (CMV) duodenitis. The diagnosis was confirmed by the positivity of circulating CMV-DNA (6,080 IU/mL titer) and by duodenal histopathological findings (Figure 2b,c,d). CMV serologic test showed positive IgG (154 U/mL; positive

 \geq 14 U/mL) and borderline IgM at diagnosis. Helicobacter pylori and Epstein-Barr encoded RNA were not found on the histologic specimens.

Enoxaparin was immediately stopped, and ganciclovir (5 mg/kg BID) was started. The patient also underwent a CT-scan of the abdomen, which showed pancreatitis with a non-homogeneous pattern of the pancreatic head and peripancreatic fluid collection (Figure 1b). Pancreatic amylases and lipases were only slightly increased (59 and 63 U/L, respectively). The clinical evolution was favorable, as abdominal pain disappeared, and pancreatic enzymes returned within the normal range in few days, allowing early enteral refeeding. The CMV-DNA titer dropped to 1,320 IU/mL after 12 days of treatment with ganciclovir. On day 43 from admission, the patient was successfully discharged by the COVID Unit.

Discussion. Gastrointestinal (GI) symptoms, including anorexia, diarrhea, and abdominal pain, have been observed in near one-fourth of COVID-19 patients.¹ They have been attributed to a direct injury by SARS-CoV-2 on enterocytes, which highly express the viral receptor angiotensin-converting enzyme 2 (ACE2),^{2,3} although the direct contribution of the virus to this plethora of symptoms is uncertain. In small COVID-19 series, GI bleeding,4 and pancreatitis⁵ have also been reported as possible complications of SARS-CoV-2 infection. Upper endoscopy has been performed rarely in COVID-19 patients, with some retrieving of SARS-CoV-2 genetic materials whose implications remain uncertain.⁶ Nevertheless, defining the pathophysiology of GI clinical manifestations in COVID-19 is critical for appropriate treatment.

Here we describe a patient who developed a clinically relevant GI bleeding due to severe duodenitis with multiple ulcers and pancreatitis on day 18 of severe

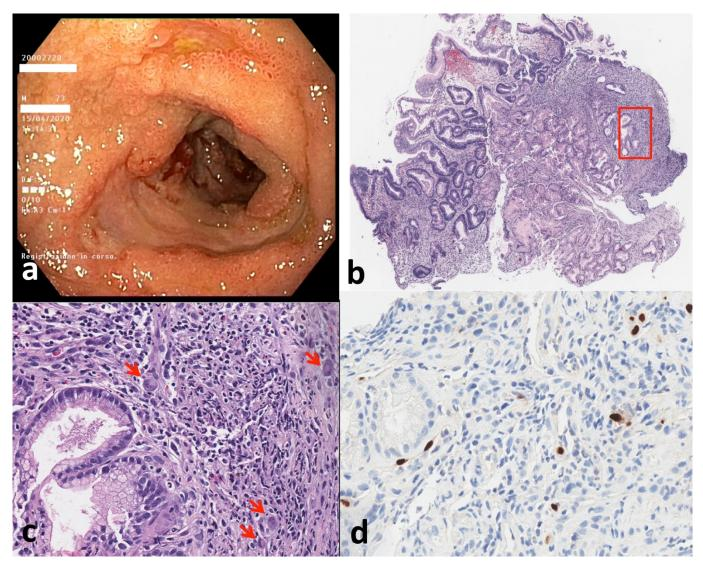

Figure 2. a) Upper endoscopy showing multiple large and confluent ulcers in the first and second portions of the duodenum with initial reepithelialization and an ischemic-like pattern. **b)** Duodenal ulcer biopsy H&E staining. **c)** High power view of the area highlighted in «a» H&E: large basophilic CMV inclusions within endothelial cells in the granulation tissue (arrows). **d)** High power view Immunohistochemistry showing CMV-positive cells.

COVID-19 pneumonia. Both duodenitis and pancreatitis are known as possible complications of CMV infection/reactivation in the immunocompromised host.⁷⁻¹¹ We could demonstrate that duodenitis was due to CMV, while some uncertainty remains about the etiology of pancreatitis, as histology was not feasible. Nevertheless, no obvious causes of pancreatitis were evident, as CT did not reveal gallstones, triglycerides were in the normal range, and the patient had no history of alcohol abuse or recurrent pancreatitis. Considering the whole clinical picture, the probability of CMVinduced pancreatitis was quite high in our patient. An emerging feature of severe COVID-19 patients is represented by secondary immune dysregulation,¹² heralded by marked lymphocytopenia, which involves all the lymphocyte subtypes, and functional impairment of innate immunity.^{13,14} Indeed, in our patient, we observed a marked reduction of lymphocytes, with a nadir of 260/mm³, of which CD4+ T-cells were 100/mm³, CD8+ T-cells were 39/mm³, B-cells were

33/mm³, and NK cells were 82/mm³. Since the CMV IgG test was positive, a possible explanation is the reactivation of CMV in an immunocompromised host with severe COVID-19 pneumonia. Corticosteroid treatment may have further contributed to immunodepression, while it is unlikely that the localized PCLBCL with no signs of evolution at the moment played a role. Intriguingly, CMV, and SARS-CoV-2 infections may have potentiated each other, since they share some innate immunity pathways. For example, patients affected by COVID-19, besides having a reduced number of NK and CD8+ T cells, also show functional exhaustion of these cells, with an increased expression of the inhibitory receptor NKG2A.15 NKG2A signal can suppress the cytotoxic activity of NK and CD8+ T cells, and promote viral spreading during a variety of chronic viral infections, including CMV.14 Furthermore, CMV infection can also influence the expression of NKG2A,¹⁶ and it has been linked to the pathogenesis of a number of disorders characterized by

immune dysregulation.^{17,18}

In conclusion, to the best of our knowledge, this is the first description of CMV-associated severe GI complications in a patient with COVID-19 pneumonia. We hypothesize that CMV reactivation may be due to the marked immune dysregulation during severe

References:

- Cheung KS, Hung IF, Chan PP, Lung K, Tso E, Liu R, Ng Y, Chu MY, Chung TW, Tam AR, Yip CC, Leung K-H, Yim-Fong Fung A, Zhang RR, Lin Y, Cheng HM, Zhang AJ, To KK, Chan K-H, Yuen K-Y, Leung WK. Gastrointestinal Manifestations of SARS-CoV-2 Infection and Virus Load in Fecal Samples from the Hong Kong Cohort and Systematic Review and Meta-analysis. Gastroenterology 2020, https://doi.org/10.1053/j.gastro.2020.03.065
- Hamming I, Timens W, Bulthuis ML, Lely AT, Navis G, van Goor H. Tissue distribution of ACE2 protein, the functional receptor for SARS coronavirus. A first step in understanding SARS pathogenesis. J Pathol 2004;203(2):631-637 https://doi.org/10.1002/path.1570

PMid:15141377 PMCid:PMC7167720

- Gu J, Han B, Wang J. COVID-19: Gastrointestinal Manifestations and Potential Fecal–Oral Transmission. Gastroenterology 2020. <u>https://doi.org/10.1053/j.gastro.2020.02.054</u>
- Tian Y, Rong L, Nian W, He Y. Review article: gastrointestinal features in COVID-19 and the possibility of faecal transmission. Aliment Pharmacol Ther 2020,51(9):843-851. <u>https://doi.org/10.1111/apt.15731</u> Epub 2020 Mar 31.
- Liu F, Long X, Zou W, Fang M, Wu W, Li W, Zhang B, Zhang W, Chen X, Xhang Z. Highly ACE2 Expression in Pancreas May Cause Pancreas Damage After SARS-CoV-2 Infection. Medrxiv 2020. https://doi.org/10.1101/2020.02.28.20029181
- Beattie RM, Ashton JJ, Penman ID. COVID-19 and the gastrointestinal tract: emerging clinical data. Frontline Gastroenterology 2020. https://doi.org/10.1136/flgastro-2020-101507
- Emery VC. Investigation of CMV disease in immunocompromised patients. J Clin Pathol 2001;54:84-88 <u>https://doi.org/10.1136/jcp.54.2.84</u> PMid:11215290 PMCid:PMC1731357
- Perdan-Pirkmajer K, Koren-Kranjc M, Tomsic M. A successfully treated pancreatitis caused by a CMV infection in a lupus patient. Lupus 2011;20(10):1104-5.
 <u>https://doi.org/10.1177/0961203311398514</u> PMid:21562021
- 9. Terada T. Cytomegalovirus-associated severe fatal necrotizing pancreatitis in a patient with interstitial pneumonitis treated with steroids. An autopsy case. JOP 2011, 12(2):158-61.

COVID-19 pneumonia, which in turn may be further influenced by the use of immuno-regulatory drugs (e.g., glucocorticoids, tocilizumab, and others)[].¹⁹ This complication, potentially treatable, may be overlooked in patients with COVID-19 and secondary immune dysfunction.

- Kamalkumar BS, Agarwal SK, Garg P, Dinda A, Tiwari SC. Acute pancreatitis with CMV papillitis and cholangiopathy in a renal transplant recipient. Clin Exp Nephrol 2009, 13(4):389-91 <u>https://doi.org/10.1007/s10157-008-0123-9</u> PMid:19142576
- Sakakibara Y, Nakazuru S, Kodama Y, Mita E. Acute pancreatitis caused by cytomegalovirus-associated duodenal papillitis. Annals of Gastroenterology 2017. <u>https://doi.org/10.20524/aog.2017.0188</u>
- Li H, Liu L, Zhang D, Xu J, Dai H, Tang N, Su X, Cao B. SARS-CoV-2 and viral sepsis: observations and hypotheses. Lancet 2020. <u>https://doi.org/10.1016/S0140-6736(20)30920-X</u>
- Giamarellos-Bourboulis EJ, Netea MG, Rovina N, Akinosoglou K, Antoniadou A, Antonakos N, et al. Complex Immune Dysregulation in COVID-19 Patients with Severe Respiratory Failure. Cell Host & Microbe 2020. https://doi.org/10.1016/j.chom.2020.04.009
- Antonioli L, Fornai M, Pellegrini C, Blandizzi C. NKG2A and COVID-19: another brick in the wall. Cellular & Molecular Immunology 2020, 17:672–674.
 - https://doi.org/10.1038/s41423-020-0450-7
- Zheng, M, Gao Y, Wang G, et al. Functional exhaustion of antiviral lymphocytes in COVID-19 patients. Cell Mol Immunol 2020, 17:533– 535. <u>https://doi.org/10.1038/s41423-020-0402-2</u>
- Foley B, Cooley S, Verneris MR, et al (2012) Cytomegalovirus reactivation after allogeneic transplantation promotes a lasting increase in educated NKG2C+ natural killer cells with potent function. Blood 2012, 119(11):2665-2674.
 - https://doi.org/10.1182/blood-2011-10-386995
- Halenius A, Hengel H. Human Cytomegalovirus and Autoimmune Disease. BioMed Res Intern 2014. <u>https://doi.org/10.1155/2014/472978</u>
- Jaiswal S.R., Malhotra P., Mitra D.K., Chakrabarti S., Focusing on a unique, innate memory cell population of natural killer cells in the fight against COVID-19: harnessing the ubiquity of cytomegalovirus exposure. Mediterr J Hematol Infect Dis 2020, 12(1): e2020047, https://doi.org/10.4084/MJHID.2020.047
- Sanders JM, Monogue ML, Jodlowski TZ, Cutrell JB. Pharmacologic Treatments for Coronavirus Disease 2019 (COVID-19) A Review. JAMA 2020. <u>https://doi.org/10.1001/jama.2020.6019</u>